Utilisation du CT, CTA et CTP dans l'évaluation de l'AVC aigu avec l'emphase sur la sélection des candidats appropriés pour la thrombectomie.

Donatella Tampieri MD,FRCP(C)
Professor of Radiology, Neurology and Neurosurgery
Montreal Neurological Hospital and Institute
McGill University Health Center
Montreal, Quebec, Canada





Disclosure

 I have no conflict of interest to disclose for the content of this lecture.

Learning Objectives

- 1) Review the CT and CTA findings in acute stroke;
- 2) Review the imaging inclusion criteria for Thrombectomy candidates;
- 3) Optimize the use of CT and mCTA to provide rapid decision for Thrombectomy;
- 4) Discuss management of exemplary cases.

TIME IS BRAIN!!!!



•1.9 million of neurons 13.8 billion synapses, and 12 km of axonal fibers are lost every minute following an ischemic stroke in a large supra-tentorial artery territory

Cincinnati Stroke Scale

```
FACE
ARM
SPEECH
TIME
```

If the 3 findings are present 85% probability of a stroke.

Summary Results of Trials

	MR CLEAN		ESCAPE		EXTEND-IA		SWIFT-PRIME		REVASCAT	
Pts	500		316		70		196		206	
Circulation	Anterior		Anterior		Anterior		Anterior		Anterior	
Imaging	CT-CTA		CT-CTA dynamic		CT-CTA- CTP		CT-CTA- CTP		CT-CTA	
Time Window	6		12		6		6		8	
Pt's Age	65		70		69		66		66	
RANDOMIZATION	ENDO	CTRL	ENDO	CTRL	ENDO	CTRL	ENDO	CTRL	ENDO	CTRL
NIHSS	17	18	16	17	17	13	17	17	17	17
IV-TPA (%)	87.1	90.6	72.7	78.7	100%		100%		68	77.7
Perfusion Delay (h)	5.5		4.0		4.1		4.2		5.9	
mRS 0-2 at 90days (%)	32.6	19.1	53	29.3	71.4	40	60.2	35.3	43.7	28.2
NNT	7		4		3		4		6	
Symptomatic ICH	7.7	6.4	3.6	2.7	0	6	0	3	4.9	1.9
Death at 90 days(%)	18.9	18.4	10.4	19	9	20	9	12	18.4	15.5

Volumetric Multiphase CTA VmCTA Goal of imaging: (72 secs acquisition time)

- P- Parenchyma: ASPECT SCORE;
- P- Pipes: Site of Occlusion;
- C- Collaterals: Viability of Collaterals.

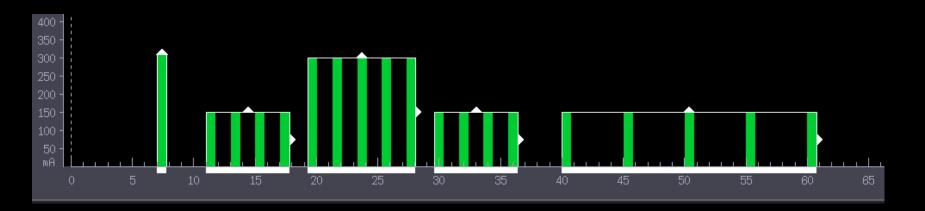

P- Parenchyma

Quantification of the Ischemic Area on CT Plain

- ASPECTS: The Alberta Stroke Program Early CT score 2001.
- 10 points topographic imaging score
- MCA territory divided into 10 regions each of which is given 1 point.
- For each area involved 1 point is deducted from that score.

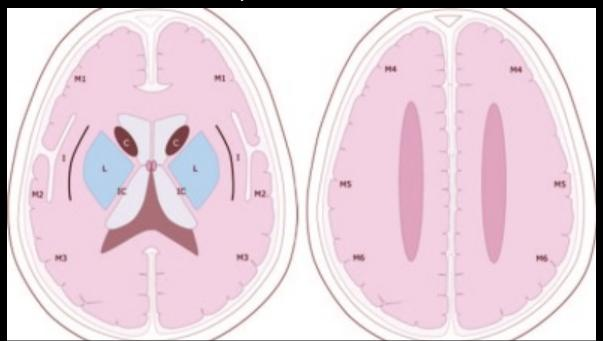

Neuroimaging Clin N Am. 2005 May;15(2):409-19, xii.

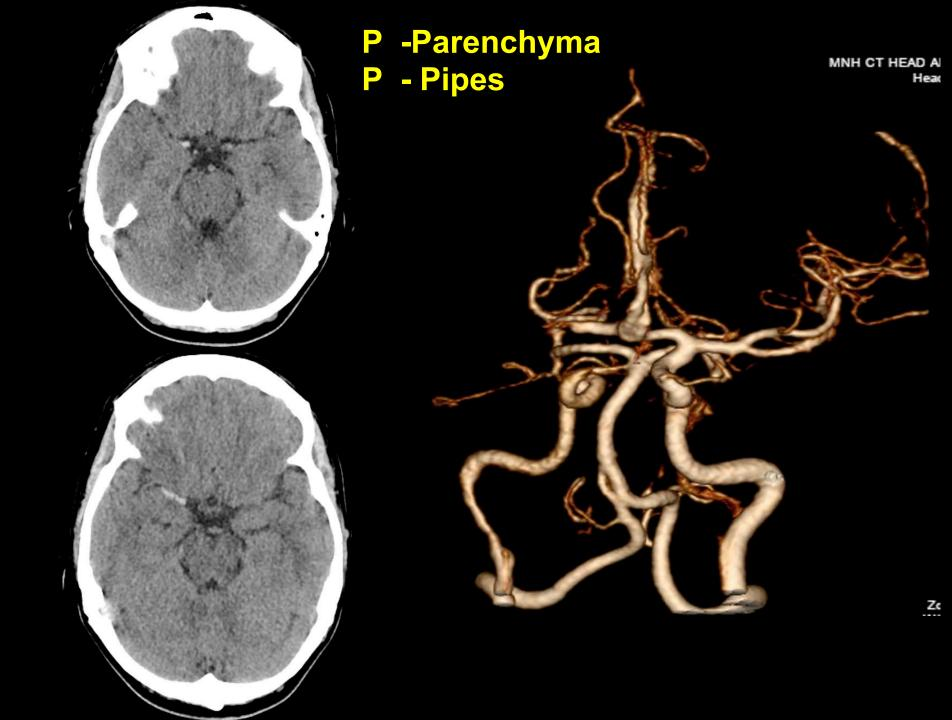

Role of TTP as predictor of Final Stroke territory

- Pilot study including the CTP of a total of 11 patients presenting with anterior circulation stroke referred to our Institution prior to the Escape trial who did not undergo any IV or IA recanalization.
- These parameters were calculated:
 - 1) ASPECT score on initial CT head;
 - 2) Volumetric measurement of the TTP increased area on the CTP obtained on admission;
 - 3) Volumetric measurement of the stroke calculated on the CT follow up.
- The result of the Pearson Correlation test is = 0.725, the correlation is significant p value=0.012.
- If a large volume of elongated TTP is present on the CTP in the hyper-acute phase of the stroke, we can expect a large volume of ischemia in the follow up CT

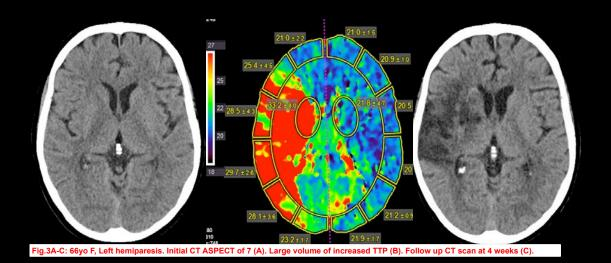

Role of TTP in Small Strokes: Pilot study

From May to Nov 2016

a total of 96 patients arrived at our institution as code stroke

patients
(18.5%)
presente
d as a
Minor
stroke
(NIHSS
≤6)

12 patients (12.5%) met the inclusion criteria

- All 12 patients had whole brain CT perfusion abnormalities and all presented abnormal time to peak. Four (33.3%) patients had concomitant abnormal cerebral blood flow and cerebral blood volume.
- 10 (83.3%) patients had cortical ischemic lesions and 2 (16.6%) had Basal Ganglia ischemic lesions.
- The results suggest that the time to peak map is a very useful technique in the detection of small ischemic lesions in patients with minor strokes.

Exemplary Case

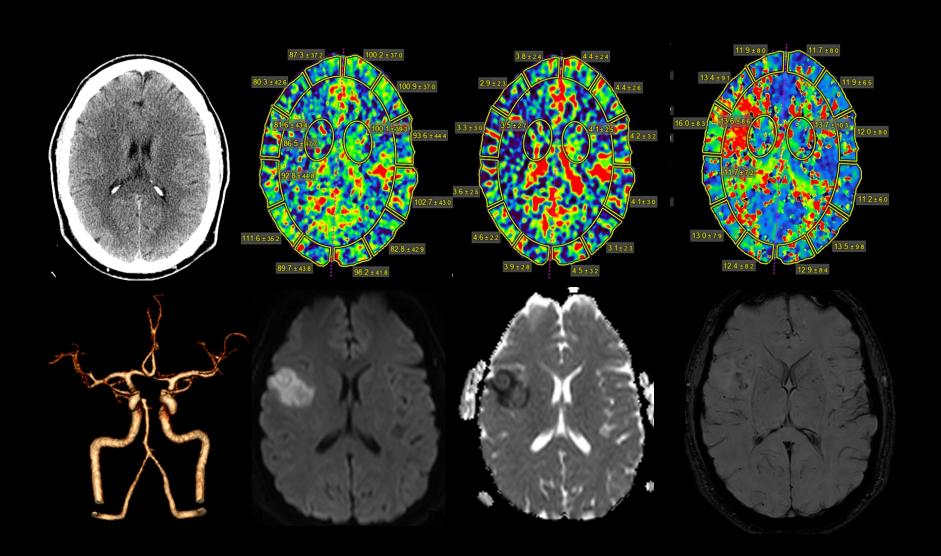

Collaterals: presence of cortico-cortical anastomosis towards the infarcted area

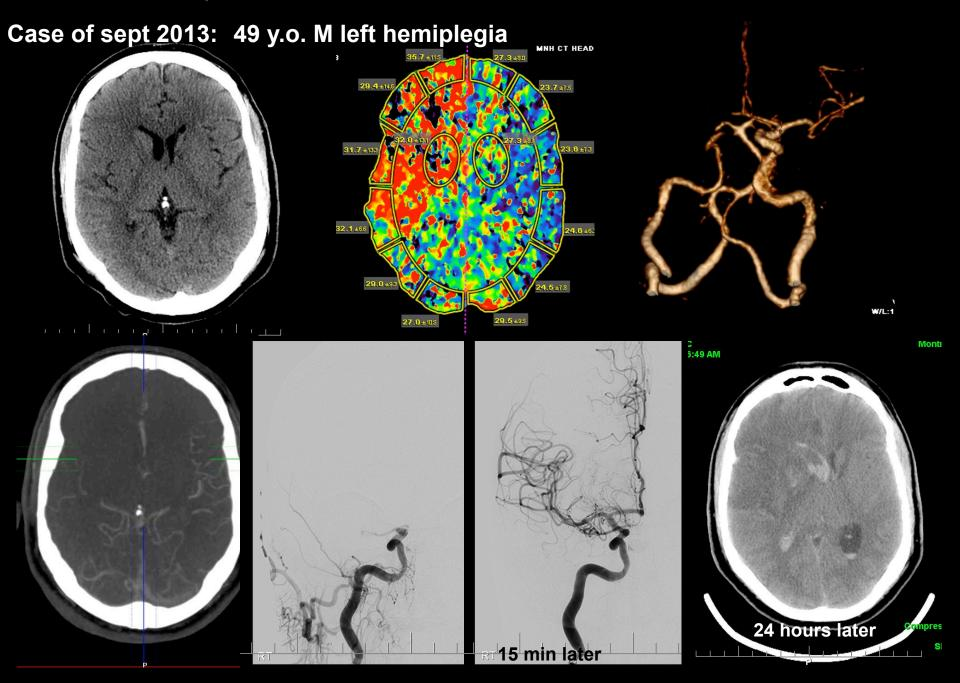

C - Collaterals

Rt MCA Occlusion early arterial

Late arterial: exactly 6 secs

Late phase exactly 12 secs since early arterial

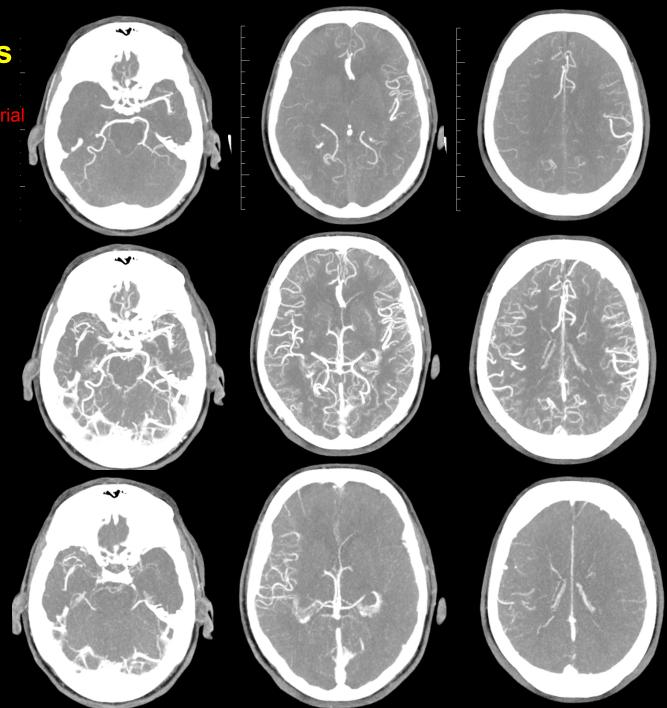

19 year-old female patient with right arm weakness

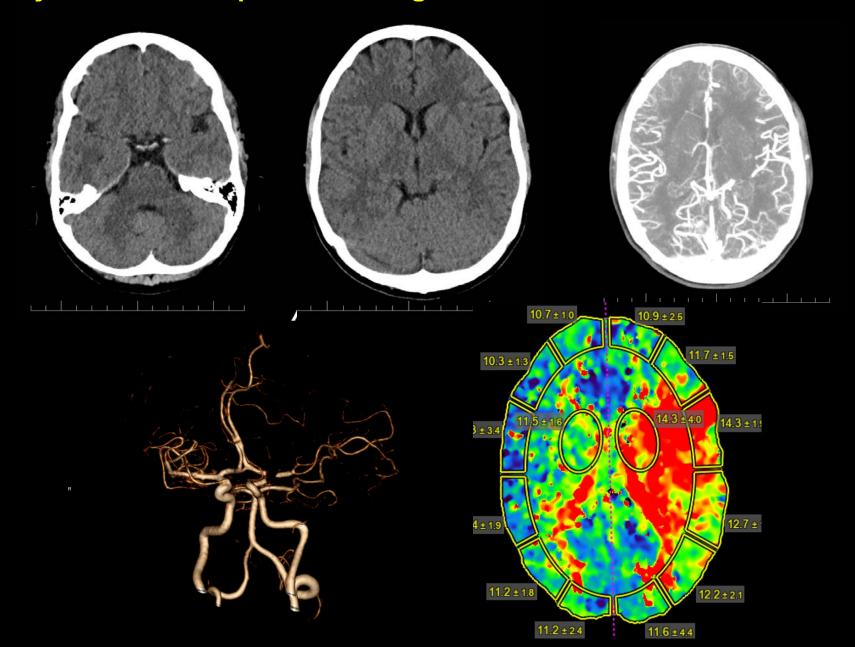

Mechanical Thrombectomy

 Insertion of a device in the occluded artery that enables to fragment then aspirate or remove the clot.

• Devices:

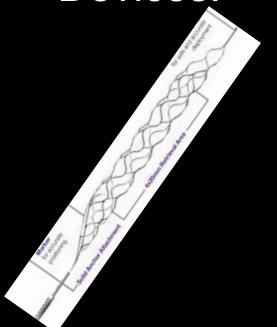

Merci

Penumbra

Solitaire

Trevo



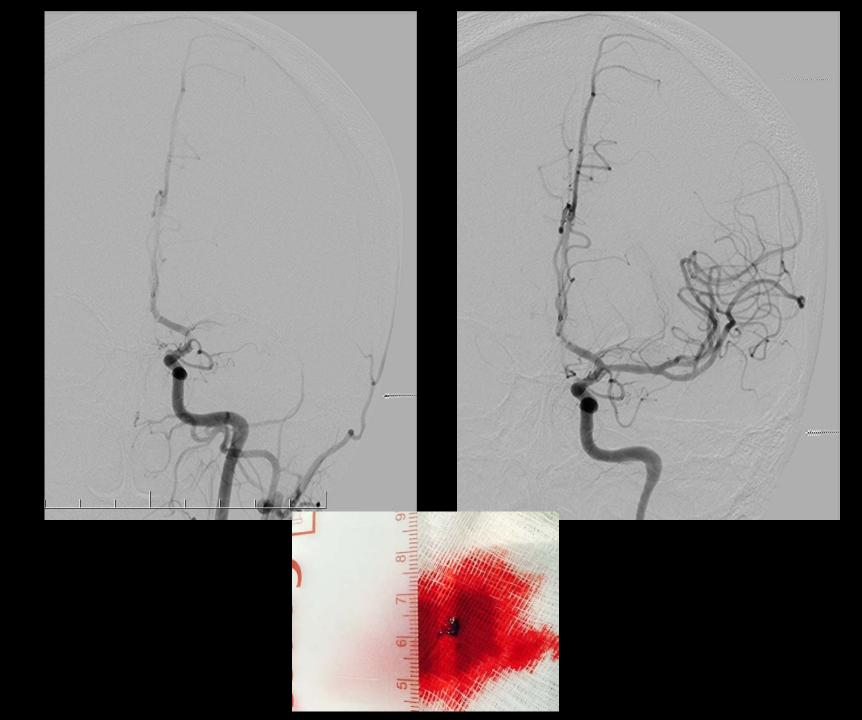

Conclusions: Rapid Imaging Selection VmCTA

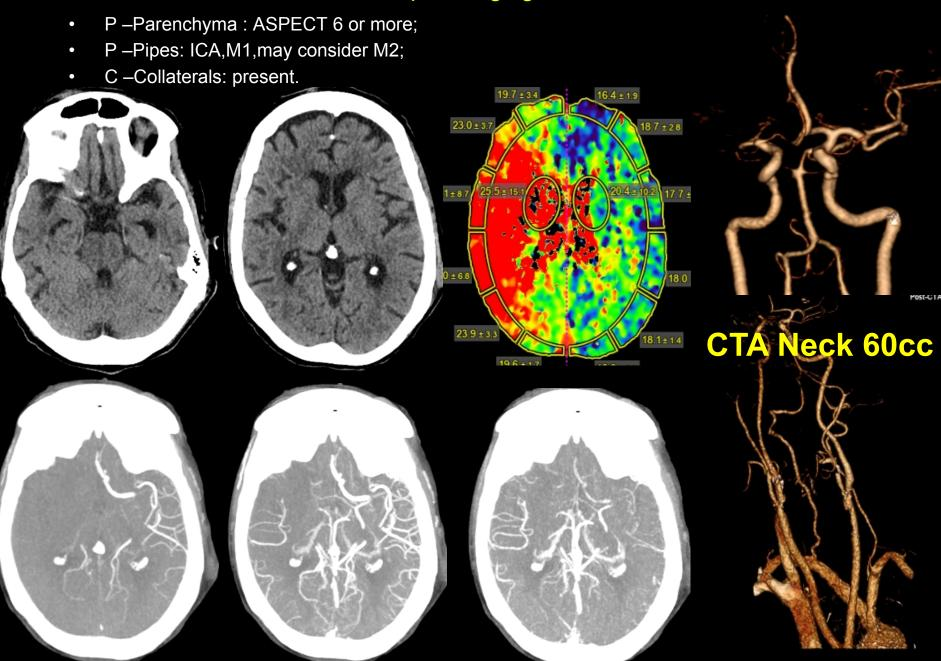

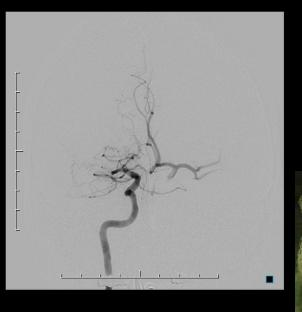

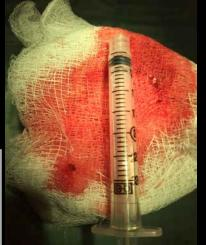

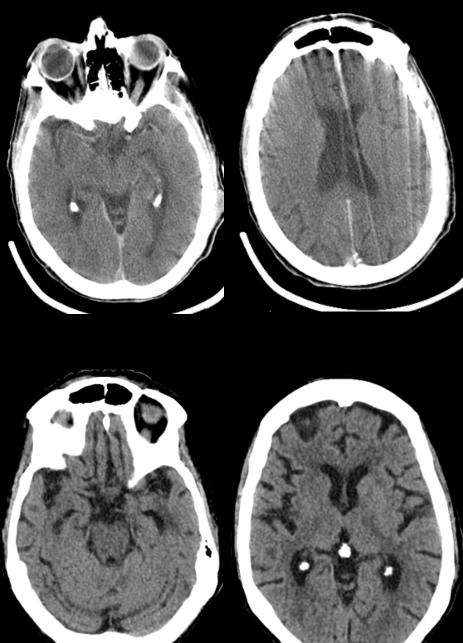

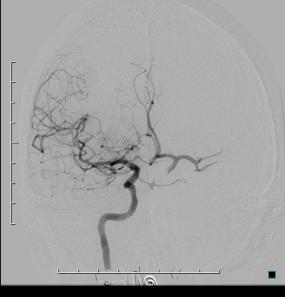

Thank You!



donatella.tampieri@mcgill.ca

