Mot de passe du 22 novembre 2013 : rein2211 Password, November 22nd, 2013 : rein2211

Heparin-Induced
Thrombocytopenia
Causing Graft
Thrombosis and
Bowel Ischemia post
Endovascular
Aneurysm Repair



Abdulmajeed Altoijry, MD, MSc PGY3 Vascular Surgery McGill University

Potential conflict of interests

Société des sciences vasculaires du Québec (SSVQ) Journée d'Actualités en sciences vasculaires 22 novembre 2013

Dr. Abdulmajeed Altoijry, Presenter

No conflict of interests to declare



Introduction

Heparin

- Commonly used as an anticoagulant.
- Prevention and treatment of thromboembolism.
- Vascular and cardiac surgery procedures.
- Bleeding and thrombosis may occur.



Introduction. Cont,

- Heparin-induced thrombocytopenia (HIT).
- Known complication of heparin therapy.
- Sudden fall in the platelet count and usually appears a few days after the start of heparin.
- Slight decrease in platelet count (HIT-I)
- Complicated by thrombotic events (HIT-II).
- Vascular procedures; endovascular interventions, ? literature for HIT.



Case report

- 70-year-old male.
- PMH: HTN, DLP, CAD and prostate carcinoma.
- Elective endovascular repair of an infrarenal abdominal aortic aneurysm.



CT angiogram images (pre-op)

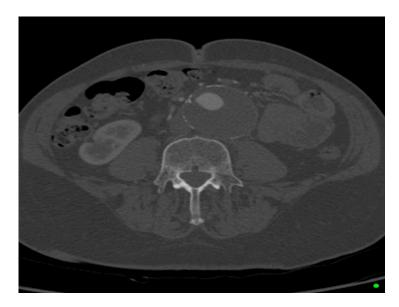

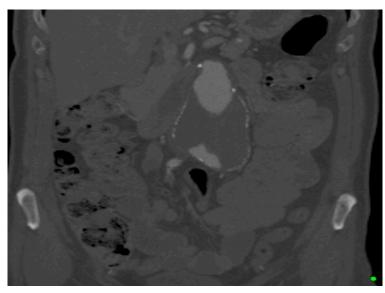

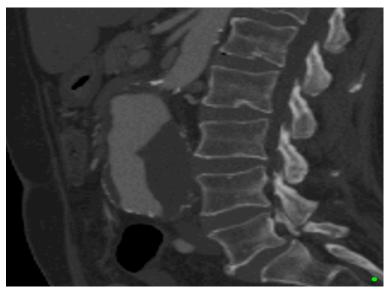

Case report

- Endurant[™], aorto-uni-iliac graft, amplatzer occluder of the left common iliac artery, and a right-to-left femoralfemoral bypass with Dacron graft.
- 5000 IUs of unfractionated heparin (UFH) was given intravenously (intraOP).
- Discharged on post-operative day 1 after an uneventful postoperative course.

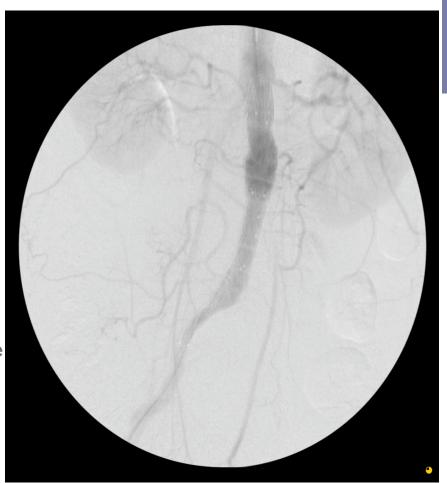



Case report. Cont,

12 days later:

- Bloody diarrhea and general malaise.
- Abdominal exam was unremarkable; faint pulse in the femoral-femoral bypass graft and distal pedal pulses were not palpable.
- Platelet count was only 18,000.
- Duplex ultrasound: patent right to left femoral-femoral bypass with thrombus visualized throughout the graft.
- ABI: 0.48 and 0.45 for the right and left side respectively.



CTA abdomen and pelvis:

- Thrombosis of the aortic graft including the SMA and the femoral-femoral graft.
- No endoleak, the IMA was thrombosed and the IIAs were patent.
- Edema and thickening of the large bowel wall, no evidence of transmural bowel ischemia..



CT angiogram images at presentation

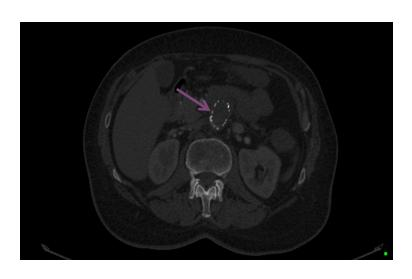

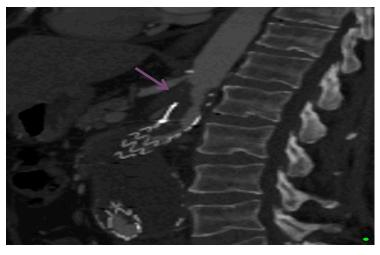

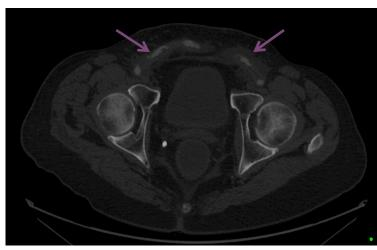

Based on the patient's clinical presentation, CT findings and drop in platelet count.

Dx:

Subclinical bowel ischemia secondary to HIT thrombosis of the aortic stent graft and the SMA.



Treatment course

- Intravenous anticoagulation (argatropan).
- Daily examination and platelet count f/u.
- Dx was confirmed by HIT immunoassay (heparin platelet factor 4).
- PLTs count (50,000 at 5 days and 80,000 at 10 days after presentation).
- Symptoms improved 10 days after presentation.
- Warfarin was started when the platelet count reached 100,000, 3 days of combined anticoagulation therapy.
- D/C home: no symptoms and normal bowel movements.



3 months follow up CT angiogram

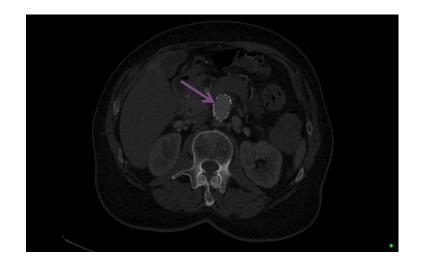

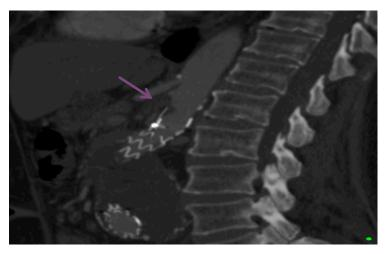

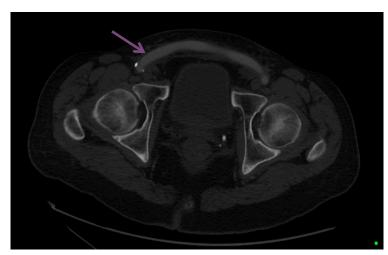

Near complete re-canalization of the endograft and femoral femoral graft and residual thrombus in the SMA origin.



CT angiogram at presentation (left) and at 3 months F/U (right)

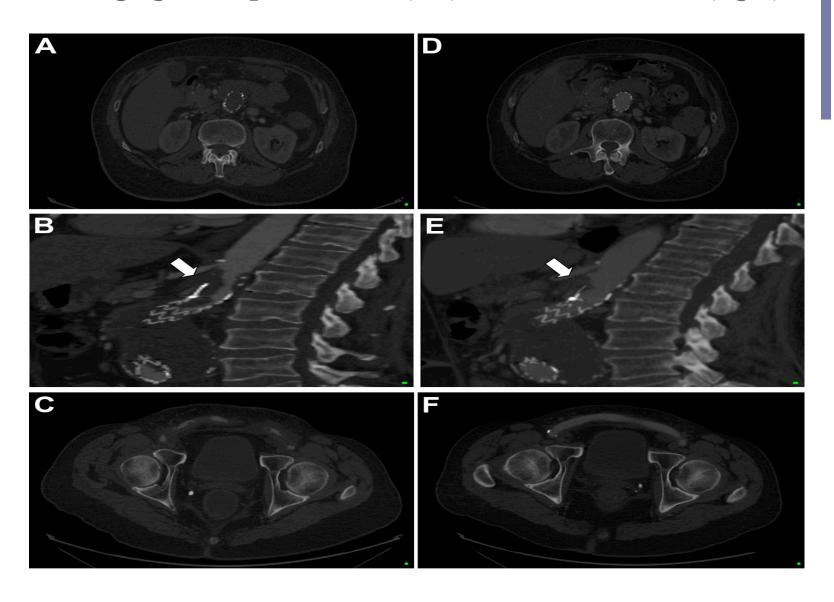

Discussion

Heparin-induced thrombocytopenia

Known complication of heparin therapy usually occurring within the first 10 days after heparin treatment has started.

Type one (HIT-I):

- The most common variant.
- Fall in platelet count within the first two days after initiation of heparin therapy.
- Correct itself with the discontinuation of heparin therapy. Thrombocytopenia, non-immune mechanism secondary to a direct effect of heparin on platelet activation.

Type two (HIT-II):

- Less common and more aggressive.
- Heparin-associated thrombocytopenia and thrombosis (HITT).
- Immune-mediated disorder associated with the formation of antibodies against the heparinplatelet factor 4 complex.



- 0.2 to 5.0% in patients exposed to heparin > 4 days,
- 0.2 % for those treated with UFH for < 4 days.
- Mortality rate $\approx 20\%$ to 30%.
- Limb amputation in 10% to 20% of unrecognized and untreated patients.
- **UFH** rather than (LMWH), **surgical patients** and **female** sex, risk factors for HIT.



Vascular surgery

- Not uncommon.
- Exact incidence is not clear, variation in the literature (as confirmed by HIT assay).
- Low as 1.9% and high as 21% in others.
- Postoperative thrombocytopenia could be due to platelet adherence to the graft material.
- To date, HIT secondary to EVAR is uncommon with unknown incidence.
- Five cases of thrombosis associated HIT-II/ three case reports.
- All of these HIT-II cases presented with either acute lower limb ischemia or lower limb deep vein thrombosis.
- Endograft thrombosis and mesenteric arterial thrombosis ischemia have not been previously reported in the literature.

The primary finding for diagnosis

■ Fall in the platelet count of more than 50%, within two weeks after using heparin therapy.

Clinical features

- Venous thrombosis and or embolism, including DVT/PE.
- Arterial thrombosis involving aorta and major limb arteries, resulting in limb ischemia.
- After endovascular procedures, also rarely manifest as thrombotic complication at the site of intervention.



Laboratory tests

- Enzyme-linked immunosorbent assay
- Platelet ¹⁴C serotonin release assay
- Heparin-induced platelet aggregation



Treatment

- Immediate cessation of any sources of heparin.
- Replacement with an anticoagulant therapy (does not cross-react with HIT antibodies).
- Danaparoid, lepirudin, fondaparinux, and argatroban.
- Warfarin should not be started:
 - Thrombocytopenia resolves.
 - Anticoagulation with one of the alternatives.
- LMWH should not be substituted for UFH after HIT develops because of frequent cross-reactivity with HIT antibodies.



Home Message!!

Unusual thromboembolic events and lack of response to heparin with a Hx of heparin exposure should raise suspicion of HIT; repeat platelet counts should be done along with other serologic tests.



Conclusion

- •Heparin-induced thrombocytopenia is a rare but potentially limb- and life-threatening adverse reaction seen in patients exposed to heparin.
- •Patients undergoing vascular and endovascular procedures in which large dose of heparin are used are at risk.
- •A high index of suspicion is required in order to diagnose it and initiate proper therapy to prevent serious thrombotic complications.



References

- 1. Linkins LA, Dans AL, Moores LK, Bona R, Davidson BL, Schulman S, et al. Treatment and prevention of heparin-induced thrombocytopenia: Antithrombotic Therapy and Prevention of Thrombosis, 9th ed: American College of Chest Physicians Evidence-Based Clinical Practice Guidelines. Chest. 2012;141(2 Suppl):e495S-530S.
- 2. Chuter TAM, Pak LK, Gordon RL, Reilly LM, Messina LM. Heparin-induced thrombocytopenia and graft thrombosis following endovascular aneurysm repair. J Endovasc Ther. 2003;10(6):1087-90.
- 3. Kolluri R, Rocha-Singh K, Sarac T, Bartholomew JR. Heparin-induced thrombocytopenia with thrombosis after endovascular aneurysm repair. Vascular and endovascular surgery. 2009;43(1):89-92.
- 4. Christiane Campolina Furquim Werneck AL, Thomas F. Lindsay. Heparin-induced thrombocytopenia and endovascular procedures: report of two cases. Jornal Vascular Brasileiro. 2009;8(3):4.
- 5. Chong BH, Castaldi PA. Platelet proaggregating effect of heparin: possible mechanism for non-immune heparin-associated thrombocytopenia. Australian and New Zealand journal of medicine. 1986;16(5): 715-6.
- 6. Martel N, Lee J, Wells PS. Risk for heparin-induced thrombocytopenia with unfractionated and low-molecular-weight heparin thromboprophylaxis: a meta-analysis. Blood. 2005;106(8):2710-5.
- 7. Warkentin TE, Sheppard JA, Sigouin CS, Kohlmann T, Eichler P, Greinacher A. Gender imbalance and risk factor interactions in heparin-induced thrombocytopenia. Blood. 2006;108(9):2937-41.
- 8. Smythe MA, Koerber JM, Mattson JC. The incidence of recognized heparin-induced thrombocytopenia in a large, tertiary care teaching hospital. Chest. 2007;131(6):1644-9.
- 9. Lewis BE, Wallis DE, Berkowitz SD, Matthai WH, Fareed J, Walenga JM, et al. Argatroban anticoagulant therapy in patients with heparin-induced thrombocytopenia. Circulation. 2001;103(14):1838-43.
- 10. Lubenow N, Hinz P, Thomaschewski S, Lietz T, Vogler M, Ladwig A, et al. The severity of trauma determines the immune response to PF4/heparin and the frequency of heparin-induced thrombocytopenia. Blood. 2010;115(9):1797-803.

- 11. Jackson MR, Gillespie DL, Chang AS, Longenecker EG, Peat RA, Alving BM. The incidence of heparininduced antibodies in patients undergoing vascular surgery: A prospective study. J Vasc Surg. 1998;28(3): 439-44.
- 12. Calaitges JG, Liem TK, Spadone D, Nichols K, Silver D. The role of heparin-associated antiplatelet antibodies in the outcome of arterial reconstruction. J Vasc Surg. 1999;29(5):779-85.
- 13. Elalamy I, Lecrubier C, Horellou MH, Conard J, Samama MM. Heparin-induced thrombocytopenia: laboratory diagnosis and management. Ann Med. 2000;32:60-7.
- 14. Sheridan D, Carter C, Kelton JG. A Diagnostic-Test for Heparin-Induced Thrombocytopenia. Blood. 1986;67(1):27-30.
- 15. Mureebe L, Silver D. Heparin-induced thrombocytopenia: pathophysiology and management. Vascular and endovascular surgery. 2002;36(3):163-70.
- Gupta V, Tanvir R, Garg A, Gaikwad SB, Mishra NK. Heparin-induced thrombocytopenia in a case of endovascular aneurysm coiling. AJNR American journal of neuroradiology. 2007;28(1):155-8.
- 17. Sakai K, Oda H, Honsako A, Takahashi K, Miida T, Higuma N. Obstinate thrombosis during percutaneous coronary intervention in a case with heparin-induced thrombocytopenia with thrombosis syndrome successfully treated by argatroban anticoagulant therapy. Catheterization and cardiovascular interventions: official journal of the Society for Cardiac Angiography & Interventions. 2003;59(3):351-4.
- 18. Warkentin TE, Greinacher A, Koster A, Lincoff AM, American College of Chest P. Treatment and prevention of heparin-induced thrombocytopenia: American College of Chest Physicians Evidence-Based Clinical Practice Guidelines (8th Edition). Chest. 2008;133(6 Suppl):340S-80S.
- 19. Hirsh J, Heddle N, Kelton JG. Treatment of heparin-induced thrombocytopenia A critical review. Arch Intern Med. 2004;164(4):361-9.

Thank You

Merci

